# 高雄榮民總醫院甲狀腺癌麻診療指引

2019 年第一版 癌症中心甲狀腺癌醫療團隊擬定

2019 年第一版為參考美國癌症聯合委員會於 2018 年 3 月出版之甲狀腺癌臨床指引、2015 年美國甲狀腺協會治療指引及其他參考文獻,於 2019. 02. 21 由甲狀腺癌團隊相關人員劉絮穎、梁宗榮、佘筠瑩、朱志勳、孫群欽、彭南靖、邱宇莉、李恒昇、傅婷瑛、傅瑞勛、許碩修、張國楨、余明生等討論後共同修訂。

# 上一版

## 1. 化學治療處方 (Chemotherapy Regimen or metastasis)

Regimen	Agents/Dosages	Frequency
Paclitaxel	$60-90 \text{ mg/m}^2 \text{ IV}$	Weekly
(weekly)		
Paclitaxel	135-200 mg/m <sup>2</sup> IV	Every 3-4
(triweekly)		weeks
Doxorubicin	$20 \text{ mg/ m}^2 \text{ IV}$	Weekly
(weekly)		
Doxorubicin	60-75 mg/ m <sup>2</sup> IV	Every 3
(triweekly)		weeks

# 新版

## 1. 化學治療處方 (Chemotherapy Regimen or metastasis)

Regimen	Agents/Dosages	Frequency
Paclitaxel (weekly)	60-90 mg/m <sup>2</sup> IV	Weekly
Doxorubicin (weekly)	$20 \text{ mg/ m}^2 \text{IV}$	Weekly
Docetaxel	$60 \text{ mg/ m}^2 \text{IV}$	<u>(3-week)</u>
<u>(3-week)</u>		
Docetaxel +	75 mg/ m <sup>2</sup> IV+Auc x 5 mg/CCR	(3-week)
Carboplatin ( CCr		
< 60)		
<u>Docetaxel</u> +	$75 \text{ mg/ m}^2 \text{ IV} + 60 \text{ mg/ m}^2 \text{ IV}$	<u>(3-week)</u>
<u>Cisplatin</u>		
( 3-week cycle)		

# 目錄

P. 03	甲狀腺結節評估
P. 04-05	甲狀腺細胞病理學報告
P. 06	乳突癌
P. 07	單葉切除術後發現之乳突癌
P. 08	<u>濾泡癌</u>
P. 09	術後評估與治療
P. 10	美國甲狀腺協會危險分層系統
P. 11	促甲狀腺激素抑制原則
P. 12	術後放射線碘治療 (Initial Postoperative RAI therapy)
P. 12 P. 13	術後放射線碘治療 (Initial Postoperative RAI therapy) 放射線治療
P. 13	放射線治療
P. 13 P. 14	放射線治療 追蹤
P. 13 P. 14 P. 15	<u>放射線治療</u> 追蹤 復發
P. 13 P. 14 P. 15 P. 16	放射線治療       追蹤       復發       髓質癌

## 甲狀腺結節評估 - 超音波特徵

	Threshold for FNA		
Solid nodule			
• With suspicious sonographic features <sup>1</sup>	$\geq$ 1.0 cm	Yes	
• Without suspicious sonographic features	≥1.5 cm	<b></b>	FNA
Mixed cystic-solid nodule			
• With suspicious sonographic features <sup>1</sup>	Solid component >1 cm		
• Without suspicious sonographic features	Solid component >1.5 cm	No	
			Observe
Spongiform nodule <sup>2</sup>	≥2.0 cm		
Suspicious cervical lymph node <sup>3, 4</sup>	FNA node ± FNA-associated thyroid nodule(s)		

<sup>&</sup>lt;sup>1</sup>Suspicious sonographic features: Hypoechoic, microcalcifications, infiltrative margins, and taller than wide in transverse plane. Sonographic features associated with a low risk of malignancy including spongiform nodules, isoechoic or hyperechoic solid nodules, and mixed solid-cystic nodules without any of the suspicious features listed above.

.

<sup>&</sup>lt;sup>2</sup>Aggregation of multiple microcystic components in more than 50% of the volume of the nodule.

<sup>&</sup>lt;sup>3</sup>Tg washout may be helpful in diagnosis of lymph node metastases.

<sup>&</sup>lt;sup>4</sup>Suspicious lymph node features may include hypoechoic, rounded, absence of fatty hilum, cystic or partially cystic, and/or microcalcifications.

### 甲狀腺細胞病理學報告

## Benign form 良性的格式 Nondiagnostic Specimen processed and examined, but nondiagnostic due to insufficient cellularity. 2. Benign Presence of some benign-appearing follicular cells 3. BENIGN. Consistent with lymphocytic (Hashimoto's) thyroiditis. Numerous polymorphic lymphoid cells and scattered follicular cells. Lymphocytic (Hashimoto's) thyroiditis is considered. Suggest clinical correlation. Atypia 不確定的格式 Atypia of Undetermined Significance, favor reactive Presence of groups of proliferative benign-looking follicular cells. Suggest follow-up and repeat FNA cytology in the next visit. Atypia of Undetermined Significance, neoplasm cannot be excluded Presence of groups/sheets of proliferating follicular cells with obvious nucleoli/ with focal papillary arrangement, the possibility of malignancy cannot be excluded totally. Suggest further evaluation and either repeat FNA cytology 3 months later or do biopsy if clinically indicated. Suspicious for a Follicular Neoplasm. 針對濾泡型腫瘤 Suspicious for a Follicular Neoplasm. Cellular aspirate of follicular cells with a predominantly microfollicular architecture, scattered isolated cells, and scant colloid.

#### Suspicious for malignancy 疑似惡性

#### 7. Suspicious for malignancy

Presence of some sheets of proliferating follicular cells, of which some having intranuclear pseudoinclusions. Suspicious for papillary carcinoma. Presence of some atypical follicular cells with obvious nucleoli and a few pseudo-inclusion nuclei, of which the possibility of papillary carcinoma should be considered. Suggest further evaluation and do biopsy.

#### 8. Suspicious for malignancy, particularly medullary carcinoma cannot be excluded.

Presence of some small groups of small hyperchromatic cells, of which the possibility of malignancy, particularly medullary carcinoma cannot be excluded.

Suggest do biopsy if clinically indicated.

#### Malignant 確定惡性

#### 9. Positive for malignant cells.

The sections show groups of atypical follicular cells with obvious pseudo-inclusions, which is consistent with papillary carcinoma.

## 乳突癌 (Papillary Carcinoma)

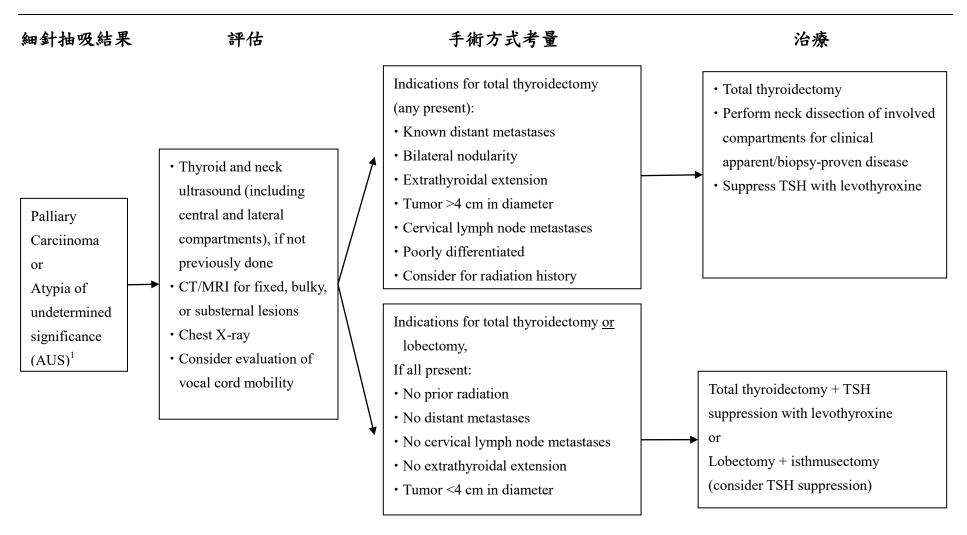

<sup>&</sup>lt;sup>1</sup>AUS with high clinical suspicion of malignancy may consider lobectomy or total thyroidectomy for definitive diagnosis/treatment.

# 單葉切除術後發現之乳突癌(Papillary carcinoma found post-lobectomy)

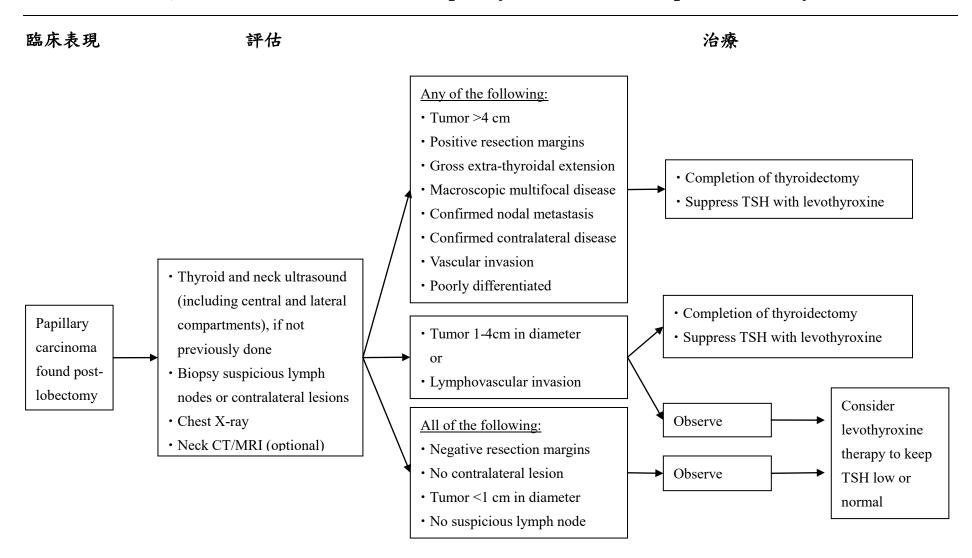

## 濾泡癌(Follicular Carcinoma)

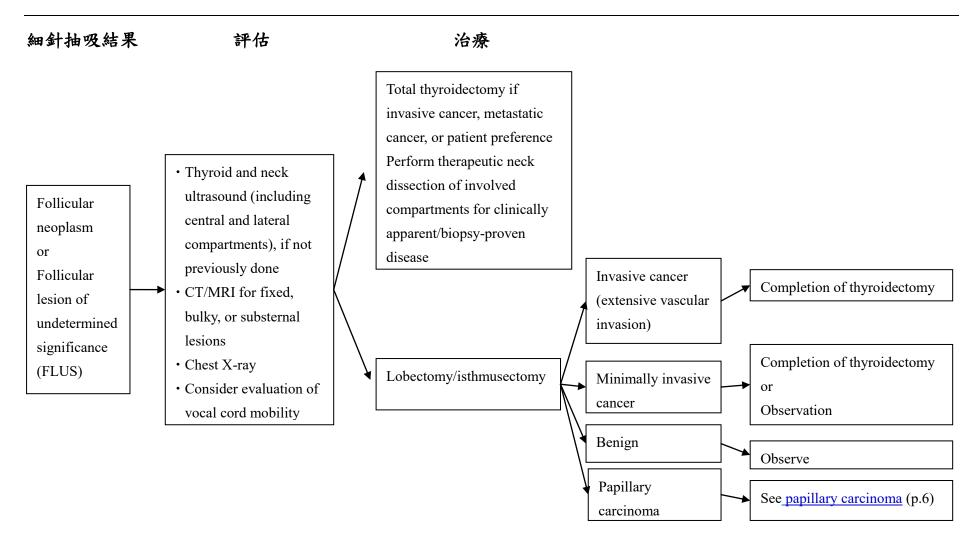

## 術後評估與治療(Postsurgical Evaluation & Treatment)

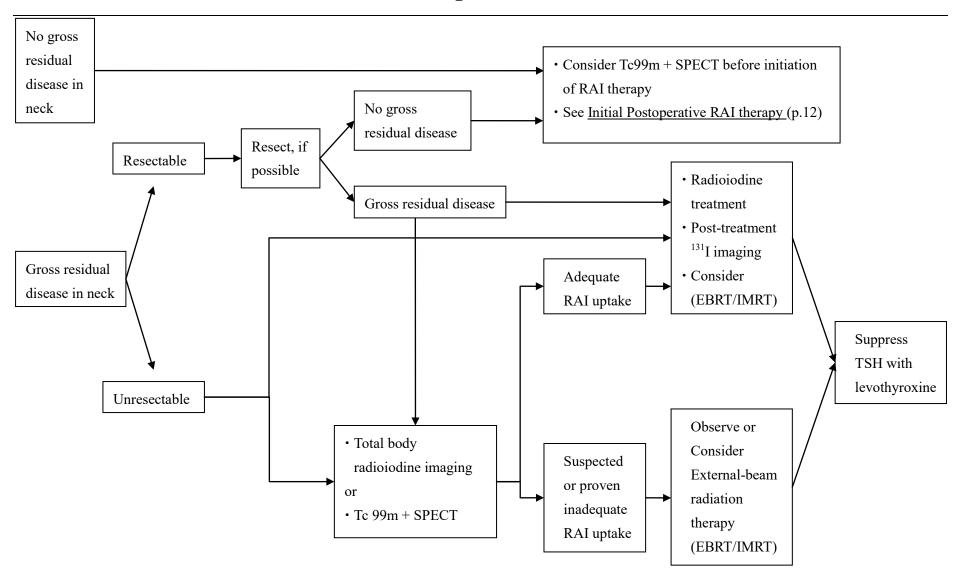

# 美國甲狀腺協會危險分層系統(ATA risk stratification system with Proposed Modifications)

	Papillary thyroid cancer (with all of the following):		
	• No local or distant metastases;		
	All macroscopic tumor has been resected		
	No tumor invasion of loco-regional tissues or structures		
	• The tumor does not have aggressive histology (e.g., tall cell, hobnail variant, columnar cell carcinoma)		
低風險	• If 131-I is given, there are no RAI-avid metastatic foci outside the thyroid bed on the first posttreatment whole-body RAI scan		
Low risk	No vascular invasion  No vascular invasion		
LOW HSK	<ul> <li>Clinical N0 or ≤5 pathologic N1 micrometastases (&lt;0.2 cm in largest dimension) <sup>a</sup></li> </ul>		
	Intrathyroidal, encapsulated follicular variant of papillary thyroid cancer <sup>a</sup>		
	Intrathyroidal, well differentiated follicular thyroid cancer with capsular invasion and no or minimal (<4 foci) vascular invasion <sup>a</sup>		
	Intrathyroidal, papillary microcarcinoma, unifocal or multifocal, including BR.		
	Microscopic invasion of tumor into the perithyroidal soft tissues		
	RAI-avid metastatic foci in the neck on the first posttreatment whole-body RAI scan		
中度風險	Aggressive histology (e.g., tall cell, hobnail variant, columnar cell carcinoma)  Papillary thyroid cancer with vascular invasion		
Intermediate risk	Clinical N1 or >5 pathologic N1 with all involved lymph nodes <3 cm in largest dimension <sup>a</sup>		
	Multifocal papillary microcarcinoma with ETE and BRAF <sup>V600E</sup> mutated (if known) <sup>a</sup>		
	Macroscopic invasion of tumor into the perithyroidal soft tissues (gross ETE)	腫瘤沒有完整切除	
	Incomplete tumor resection		
高風險	Distant metastases	<sup>a</sup> Proposed modifications, not present in the	
High risk	Postoperative serum thyroglobulin suggestive of distant metastases	original 2009 initial risk stratification system	
	Pathologic N1 with any metastatic lymph node ‡3 cm in largest dimension <sup>a</sup>		
	Follicular thyroid cancer with extensive vascular invasion (> 4 foci of vascular	invasion) <sup>a</sup>	

## 促甲狀腺激素抑制原則[Principles of Thyroid-Stimulating Hormone (TSH) Suppression]

• Because TSH is a trop	hic hormone that can stimulate the growth of cells derived from thyroid follicular epithelium, the use of
levothyroxine to main	tain low TSH levels is considered optimal in treatment of patients with papillary, follicular, or Hurthle cel
arcinoma. However, d	ata are lacking to permit precise specification of the appropriate serum levels of TSH.

- Given the potential toxicities associated with TSH-suppressive doses of levothyroxine—including cardiac tachyarrhythmias (especially in the elderly) and bone demineralization (particularly in post-menopausal women) as well as frank symptoms fo thyrotoxicosis—the risk and benefit of TSH-suppressive therapy must be balanced for each individual patients.
- Patients whose TSH levels are chronically suppressed should be counseled to ensure adequate daily intake of calcium and vitamin D.

## 術後放射線碘治療 (Initial Postoperative RAI therapy)

#### **Papillary Carcinoma**

#### RAI not tpyically recommended (if all present):

- Classic papillary thyroid carcinoma (PTC)
- Primary tumor < 2 cm
- Intrathyroidal
- · Unifocal or multifocal

#### RAI selectively recommended (if any present):

- Primary tumor 2-4cm
- High-risk histology
- Lymphovascular invasion
- Cervical lymph node metastases
- Macroscopic multifocality (one focus >1 cm)

#### RAI typically recommended (if any present):

- Gross extrathyroidal extension
- Primary tumor >4 cm
- Known or suspected distant metastases at presentation (if amenable to RAI)

#### **Recommended Dosage:**

- $\bullet$  RAI not typically recommended: 0-30 mCi
- RAI selectively recommended: 30-150 mCi
- RAI typically recommended: 100-200 mCi

#### Follicular carcinoma

#### RAI not tpyically recommended (if all present):

- Primary tumor <2 cm
- Intrathyroidal
- No vascular invasion
- Clinical NO

#### RAI selectively recommended (if any present):

- Primary tumor 2-4cm
- Minor vascular invasion
- Cervical lymph node metastases

#### RAI typically recommended (if any present):

- Gross extrathyroidal extension
- Primary tumor >4 cm
- Extensive vascular invasion
- Known or suspected distant metastases at presentation (if amenable to RAI)

## 放射線治療 (External Beam Radiation Therapy/Intensity Modulated Radiation Therapy)

- There is no major prospective, randomized trials in external beam radiotherapy but some retrospective studies showed beneficial in local control or cancer-specific survival.
- Indication of considering R/T
  - gross residual tumor/unresectable tumor, esp in no/poor RAI uptake tumor
  - extrathyroidal extension or extranodal extension.
- Dosage:
  - low-risk : 54 Gy,
  - microscopic disease: 59.4–63 Gy,
  - positive margins: 63–66 Gy,
  - macroscopic disease: 66–70 Gy.

#### 追蹤

- Physical examination, TSH and Tg measurement + antithyroglobulin antibodies
- Neck ultrasound every 6-12 months
- Chest X-ray every 6-12 months
- For patients underwent total thyroidectomy and postoperative RAI therapy, consider radioiodine imaging in the first year postoperatively
- Consider TSH-stimulated radioiodine imaging in high-risk patients, patients with previous RAI-avid metastases, or patients with abnormal Tg levels (either TSH-suppressed or TSH-stimulated), rising antithyroglobulin antibodies, or abnormal ultrasound during surveillance.
- Consider FDG-PET/CT for patients with abnormal Tg level but negative <sup>131</sup>I imaging.

## 復發 (Recurrent Disease)

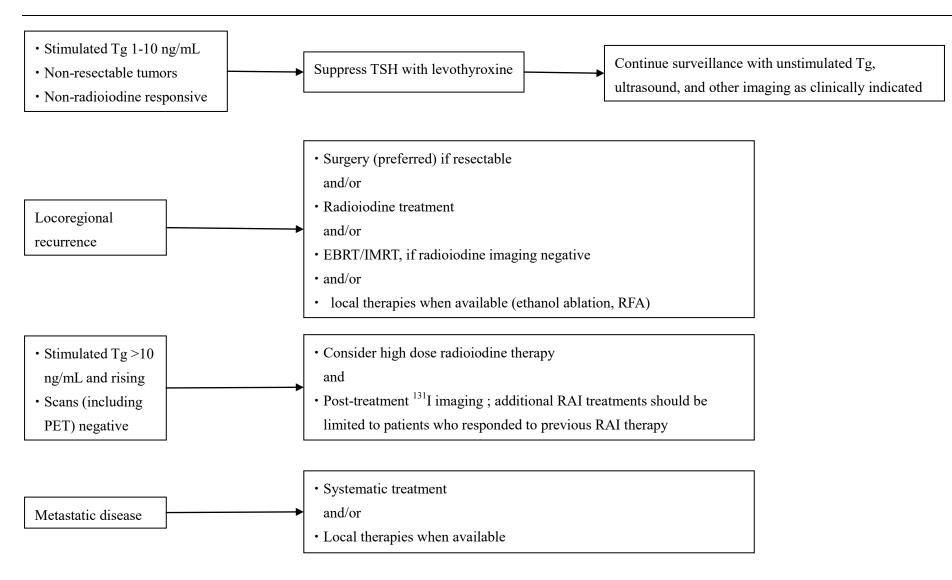

## 髓質癌 (Medullary Carcinoma)

#### 細針抽吸結果 評估 治療 • Total thyroidectomy with bilateral central neck dissection (level VI) • calcitonin, CEA, calcium • Therapeutic ipsilateral or bilateral modified neck dissection for • Pheochromocytoma clinically or radiologically identifiable disease (levels II-V) screening • Consider prophylactic ipsilateral modified neck dissection for • Conside genetic counseling high-volume or gross disease in the adjacent central neck $\geq$ 1.0 cm in • proto-oncogene mutations • Consider therapeutic EBRT/IMRT for grossly incomplete tumor (exons 10, 11, 13-16) diameter or resection when additional attempts at surgical resection have been Medullary • Thyroid and neck ultrasound bilateral ruled out thyroid (including central and lateral thyroid disease • Consider adjuvant EBRT/IMRT for gross extrathyroidal extension Carcinoma compartments) (T4a or T4b) with positive margins after resection of all gross on FNA Consider evaluation of disease and following resection of moderate-to high-volume disease vocal cord mobility in the central or lateral neck lymph nodes with extra-nodal soft Consider contrast-enhanced tissue extension CT of chest and abdomen Postoperative administration of levothyroxine to normalize TSH • Liver MRI if N1 disease or <1.0 cm in calcitonin > 400 pg/mL Total thyroidectomy with bilateral central neck dissection (level VI) diameter and • MRI or 3-phase CT of liver • Postoperative administration of levothyroxine to normalize TSH unilateral thyroid disease

## 分化不良癌 (Anaplastic Carcinoma) -1

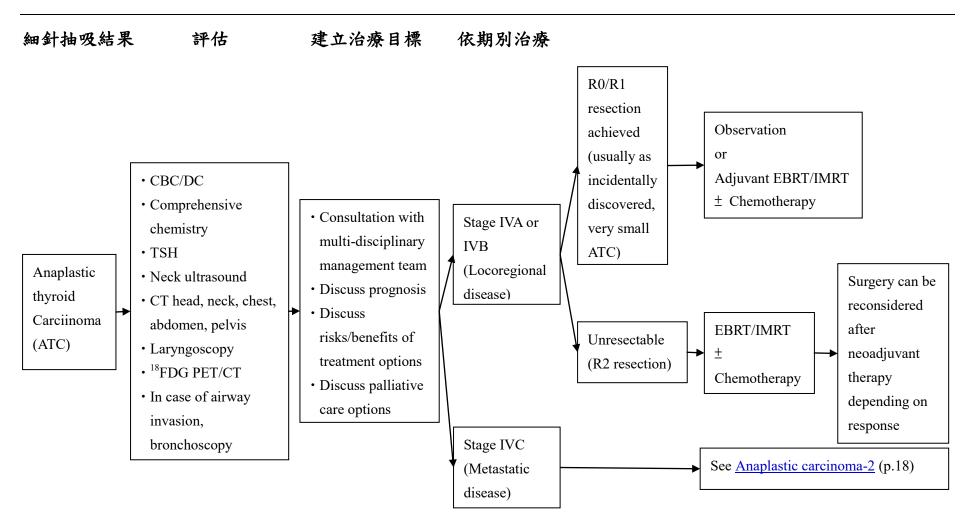

## 分化不良癌 (Anaplastic Carcinoma) -2

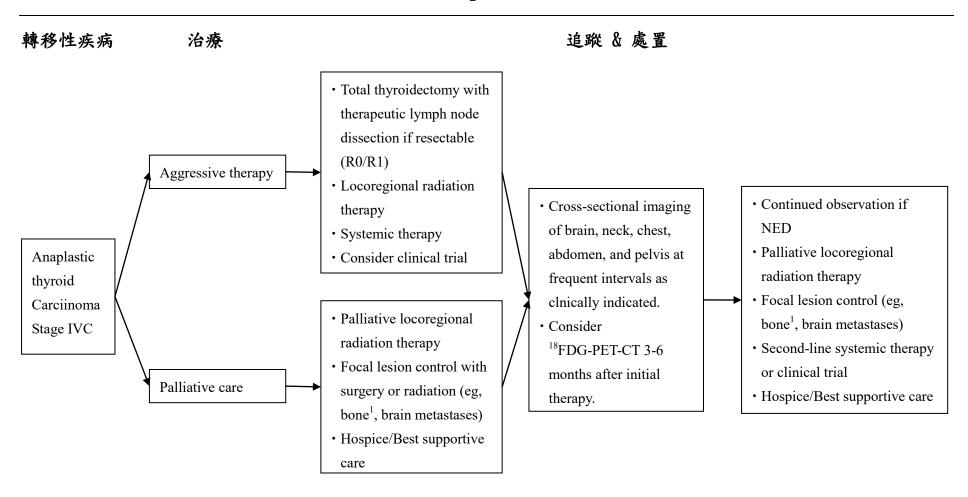

<sup>&</sup>lt;sup>1</sup>Consider use of intravenous bisphosphonates or denosumab. Denosumab and intravenous bisphosphonates can be associated with severe hypocalcemia; patients with hypoparathyroidism and vitamin D deficiency are at increase risk.

# Metastasis 第一線治療

## 1. RAI therapy

# 2. 標靶治療處方 (Kinase Inhibitor Therapy or metastasis)

Regimen	Agents/Dosages	Frequency
Sorafenib (Nexavar)	400mg Oral	Twice daily (BID)

# 3. 化學治療處方 (Chemotherapy Regimen or metastasis)

Regimen	Agents/Dosages	Frequency
Paclitaxel (weekly)	$60-90 \text{ mg/m}^2 \text{ IV}$	Weekly
Doxorubicin (weekly)	$20 \text{ mg/m}^2 \text{ IV}$	Weekly
Docetaxel (3-week)	$60 \text{ mg/m}^2 \text{ IV}$	(3-week)
Docetaxel + Carboplatin	75 mg/ m <sup>2</sup> IV+Auc x 5 mg/CCR	(3-week)
( CCr < 60)		
Docetaxel + Cisplatin	75 mg/ m <sup>2</sup> IV+60 mg/ m <sup>2</sup> IV	(3-week)
(3-week cycle)		

## 参考資料(Reference)

- 1. NCCN Clinical Practice Guideline in Oncology, Thyroid Carcinoma, Version 3.2018
- 2. 2015 American Thyroid Association Management Guidelines for Adult Patients with Thyroid Nodules and Differentiated Thyroid Cancer
- 3. Cibas ES, Ali SZ 2009 The Bethesda System For Reporting Thyroid Cytopathology. Am J Clin Pathol 132:658–665.
- 4. Edge SB, Byrd DR, Compton CC, Fritz AG, Greene FL, Trotti A (eds) AJCC Cancer Staging Manual. 7th edition. Springer-Verlag, New York, pp 59–64.
- 5. Pacini F, Castagna MG, Brilli L, Pentheroudakis G; ESMO Guidelines Working Group. Thyroid cancer: ESMO Clinical Practice Guidelines for diagnosis, treatment and follow-up. Ann Oncol. 2012 Oct;23 Suppl 7:vii110-9..
- 6. Matuszczyk A, Petersenn S, Bockisch A, et al. Chemotherapy with doxorubicin in progressive medullary and thyroid carcinoma of the follicular epithelium. Horm metab Res. 2008; 40(3):210
- 7. Higashiyama T, Ito Y, Hirokawa M, et al. Induction chemotherapy with weekly paclitaxel administration for anaplastic thyroid carcinoma. Thyroid 2010;20:7-14.
- 8. Brose MS, Nutting CM, Jarzab B, et al. Sorafenib in radioactive iodine-refractory, locally advanced or metastatic differentiated thyroid cancer: a randomised, double-blind, phase 3 trial. Lancet 2014 Jul 26;384(9940);319-28
- 9. Brierley J, Tsang R, Panzarella T, et al. Prognostic factors and the effect of treatment with radioactive iodine and external beam radiation on patients with differentiated thyroid cancer seen at a single institution over 40 years. Clin Endocrinol (Oxf) 2005;63(4):418-427.
- 10. Chen J, Tward J, Shrieve DC, et al. Surgery and radiotherapy improves survival in patients with anaplastic thyroid carcinoma: analysis of the surveillance, epidemiology, and end results 1983-2002. Am J Clin Oncol 2008: 460-464.
- 11. Chow SM, Law SCK, Mendenhall WM, et al. Papillary thyroid carcinoma: prognostic factors and the role of radioiodine and external radiotherapy. IJROBP 2002;52(3):784-795.
- 12. Foote RL, Brown PD, Garces YI, et al. Is there a role for radiation therapy in the management of Hurthle cell carcinoma? Int J Radiat Oncol Biol Phys 2003;56(4):1067-1072.
- 13. Hay ID, Hutchinson ME, Gonzalez-Losada T, et al. Papillary thyroid microcarcinoma: a study of 900 cases observed in a 60-year period. Surgery

- 2008;144(6):980-987.
- 14. Kebebew E, Greenspan FS, Clark OH, et al. Anaplastic thyroid carcinoma. Treatment outcome and prognostic factors. Cancer 2005;103(7):1330-1335.
- 15. Schwartz DL, Rana V, Shaw S, et al. Postoperative radiotherapy for advanced medullary thyroid cancer- local disease control in the modern era. Head Neck 2008;30:883-888.
- 16. Eleonora M, Cristina R, Agnese B, et al.(2017) Anaplastic thyroid carcinoma: from clinicopathology to genetics and advanced therapies. *NATURE REVIEWS ENDOCRINOLOGY*,(13):644-659.
- 17. Kenji K, Koichi K, Sachi K, et al. (2010) The Feasibility Study of Docetaxel in Patients with Anaplastic Thyroid Cancer, *Jpn J Clin Oncol* 2010;40(6)596 599
- 18. Akira S,Iwao S,Kazuhisa T,Kazuyoshi K, Shunji T,Takashi S, (2013) Chemotherapy for anaplastic thyroid cancer using docetaxel and cisplatin: report of eight cases, *Surg Today* (2013) 45:221–226